Male Reproductive Anatomy



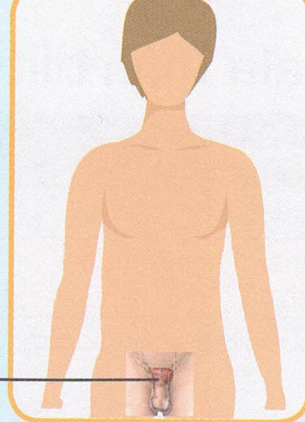

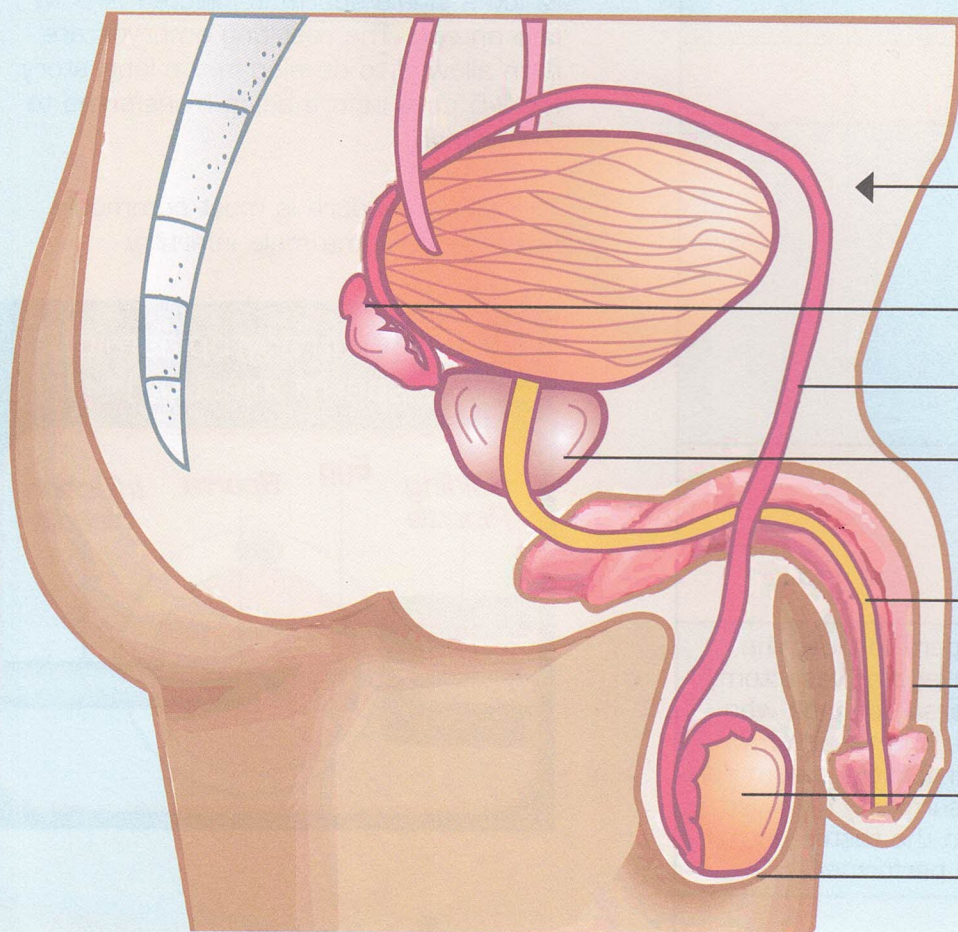

Seminal Vesicle

Vas Deferens

Prostate Gland

Urethra

Gland Penis

Testis

Scrotum